Rosai-Dorfman's Disease Mimicking Nasopharyngeal Carcinoma: A Preliminary Case Report

Ogah Stephen Agbomhekhe¹, Olatoke Fatai², Awelimobor Daniel³, Okomanyi Abraham⁴

¹Consultant Otolaryngology, Head and Neck Surgeon, Federal Medical Centre, Lokoja ²Consultant Otolaryngology, Head and Neck Surgeon and HOD Surgery, Federal Medical Centre, Lokoja ³ Consultant Pathologist, Federal Medical Centre, Lokoja ⁴ Medical Officer, Federal Medical Centre, Lokoja

ABSTRACT---- We report the case of a 28-year-old female Nigerian with Rosai-Dorfman disease mimicking Nasopharyngeal Carcinoma. Patient presented with bilateral cervical lymphadenopathy of 1 year duration, snoring of 3months duration and difficulty in breathing of 3days duration. Developed progressive worsening difficulty in breathing and restlessness. No history of weight loss, fever, or epistaxis. On physical examination, patient was in obvious respiratory distress, with signs of upper airway obstruction. Bilaterally enlarged lymph nodes at level 5 and non-tender. Throat examination showed an obvious postnasal mass on tongue depression with a metallic tongue depressor. Plain soft tissue neck radiograph revealed narrowed pharyngeal airway caused by a soft tissue mass. Patient was resuscitated and taken to the theatre for emergency tracheostomy, Examination Under Anaesthesia of the postnasal space showed a spherical firm mass which was biopsied. Histology report revealed the mass to be Rosai-Dorfman's disease. Patient was commenced on low dose prednisolone and the mass is regressing.

Keywords----Rosai-Dorfman, disease, nasopharyngeal, carcinoma

1. INTRODUCTION

Rosai-Dorfman's disease is a rare disease characterized by massive lymphadenopathy due to the accumulation of histiocytic cells in the lymph nodes; hence the alternative name of Sinus histiocytosis with massive lymphadenopathy. The disease was reported in 1969 by two Pathologists Rosai J and Dorfman RF as a rare histiocytic disorder [1]. Presentation may be nodal or extra-nodal in nature. In the nodal type, the disease involves primarily the lymph nodes. Most commonly involve are lymph nodes of the cervical region. There may be in addition constitutional symptoms in which the disease may mimic tuberculous lymphadenitis [2].

In the extra-nodal disease, a variety of organs are involved which may include the skin, respiratory system, kidneys and the brain. If the airway is involved, the patient may present with signs and symptoms of upper airway obstruction which may necessitate surgical intervention. Patients presenting with isolated intracranial disease tend to be older and with poorer prognosis [3]. It has been found that bone marrow transplantation as treatment for acute lymphoblastic leukemia or after Hodgkin's and non-Hodgkin's disease may results in the development of the disease [4]. The role of an infective agent such as viral or bacterial infection has not been fully established [5].

2. CASE REPORT

We report the case of a 28-year-old female Nigerian with Rosai-Dorfman disease mimicking Nasopharyngeal Carcinoma. Patient presented with bilateral cervical lymphadenopathy of 1 year duration, snoring of 3months duration and difficulty in breathing of 3days duration. Patient was well until a year prior to presentation when she developed bilateral, painless cervical lymphadenopathy, with associated snoring, nasal discharge and progressive nasal obstruction. There was no history of epistaxis, weight loss or fever. Developed difficulty in breathing which was slowly progressive in nature.

Past medical history showed that patient had lymph node excision 2 years prior to presentation and was then treated for tuberculosis. There was no other medical problem and patient was not on any medication prior to presentation.

On physical examination, patient was in obvious respiratory distress, with signs of upper airway obstruction. Plain soft tissue neck radiograph revealed narrowed nasopharyngeal airway by a soft tissue mass in the nasopharynx. Patient was resuscitated and taken to the theatre for emergency tracheostomy and nasopharyngeal mass biopsy (Figure1: At presentation, mass exposed with a metallic tongue depressor and figure 2: same patient 3rd day post tracheostomy).

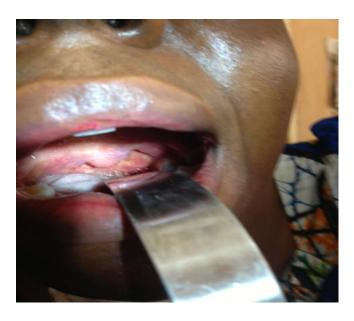

Figure 1: At presentation, mass exposed with a metallic tongue depressor.

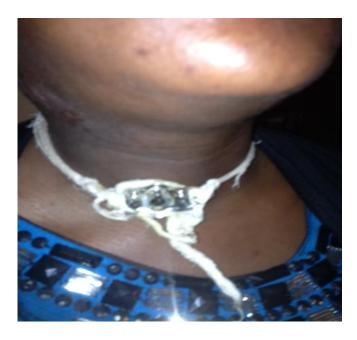

Figure 2: Patient 3rd day post tracheostomy

Histology report showed the mass to be Rosai-Dorfman's disease as shown in figures 3 - 6 (micrographs). Patient was commenced on low dose prednisolone and we are still following up this patient.

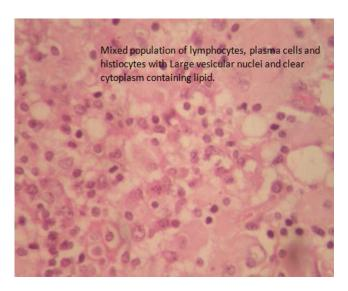

Figure 3: Mixed population of lymphocytes, plasma cells and histiocytes with large vesicular nuclei and clear cytoplasm containing lipid.

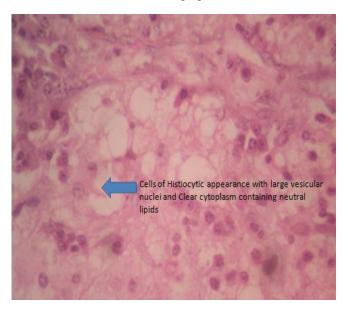

Figure 4: Cells of histiocytic appearance with large vesicular nuclei and clear cytoplasm containing neutral lipids.

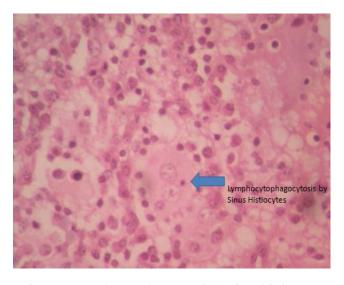

Figure 5: Lymphocytophagocytosis by sinus histiocytes.

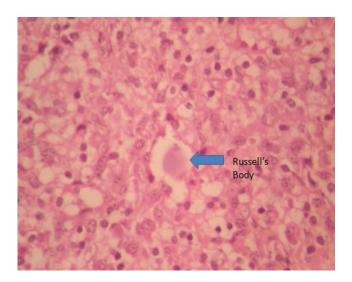

Figure 6: Russell's body

The diagnosis is based on the histology of the biopsied tissue showing lymphocytes and other inflammatory cells residing within the cytoplasm of the histocytes and a positive staining for CD68 and S-100 as confirmatory.

3. TREATMENT

Treatment depends on the types, presentation, severity and disease complications, if any. Most times the disease run a benign course and so treatment may therefore be unnecessary.

However, treatment is warranted in patients with severe extra-nodal disease involving vital organs with life threatening complication as in the index case[6].

Surgery may be needed for lymph node biopsy to make a histological diagnosis and to relieve upper airway obstruction as in this case[6]. In cases where complete resection of the mass may not be feasible, then partial resection to relief immediate symptoms may be aimed at. In some cases adjuvant chemotherapy has been found to be successful in achieving remission[7]. Radiotherapy has been shown to have limited efficacy while systemic corticosteroids as been shown to be beneficial in decreasing nodal size and symptoms despite their side effects[8].

4. CONCLUSION

This report is to draw the attention of Head and Neck Surgeons to how closely this rare disease can mimic a nasopharyngeal carcinoma and the need to have an open mind when treating patients with cervical lymph node enlargement associated with postnasal mass.

5. REFERENCES

- [1]. Rosai J, Dorfman RF. Sinus histiocytosis with massive lymphadenopath y. Arch Pathol 1969; 87:63-70
- [2]. Lu D, Estalilla OC, Manning JT, et al. Sinus Histiocytosis with Massive Lymphadenopath y and Malignant Lymphoma Involving the Same Lymph Node: A Report of Four Cases and Review of the Literature. Modern Pathol 2000; 13: 414-419
- [3] Lauwers GY, Perez-Atayde A, Dorfman RF, et al. The digestive system manifestations of Rosai-Dorfman disease (sinus histiocytosis with massive lymphadenopath y): review of 11 cases. Hum Pathol 2000; 31: 380-385
- [4]. Ambati S, Chamyan G, Restrepo R, et al. Rosai-Dorfman disease following bone marrow transplantation for pre-B cell acute lymphoblastic leukemia. Pediatr Blood Cancer 2008; 51: 433-435

- [5]. Levine PH, Jahan N, Murari P, et al. Detection of Human Herpesvirus 6 in Tissues Involved by Sinus Histiocytosis with Massive Lymphadenopath y (Rosai-Dorfman Disease). J Infect Dis 1992; 166: 291-295
- [6]. Pulsoni A, Anghel G, Falcucci P, et al. Treatment of sinus histiocytosis with massive lymphadenopathy (Rosai-Dorfman disease): report of a case and literature review. Am J Hematol 2002; 69: 67-71
- [7]. Hadjipanayis CG, Bejjani G, Wiley C, et al. Intracranial Rosai-Dorfman disease treated with microsurgical resection and stereotactic radiosurgery. Case report. J Neurosurg 2003; 98: 165-168
- [8]. Scheel MM, Rady PL, Tyring SK, et al. Sinus histiocytosis with massive lymphadenopathy: presentation as giant granuloma annulare and detection of human herpesvirus 6. J Am Acad Dermatol 1997; 37: 643-646